
Clinical Quiz

What is the Diagnosis?

SWY To, GWK Poon

Case

Ethan is a 2-year-old boy, born full term with good past health. He presented to a private dermatologist with skin lesions over wrists, heels and legs (Figure 1).



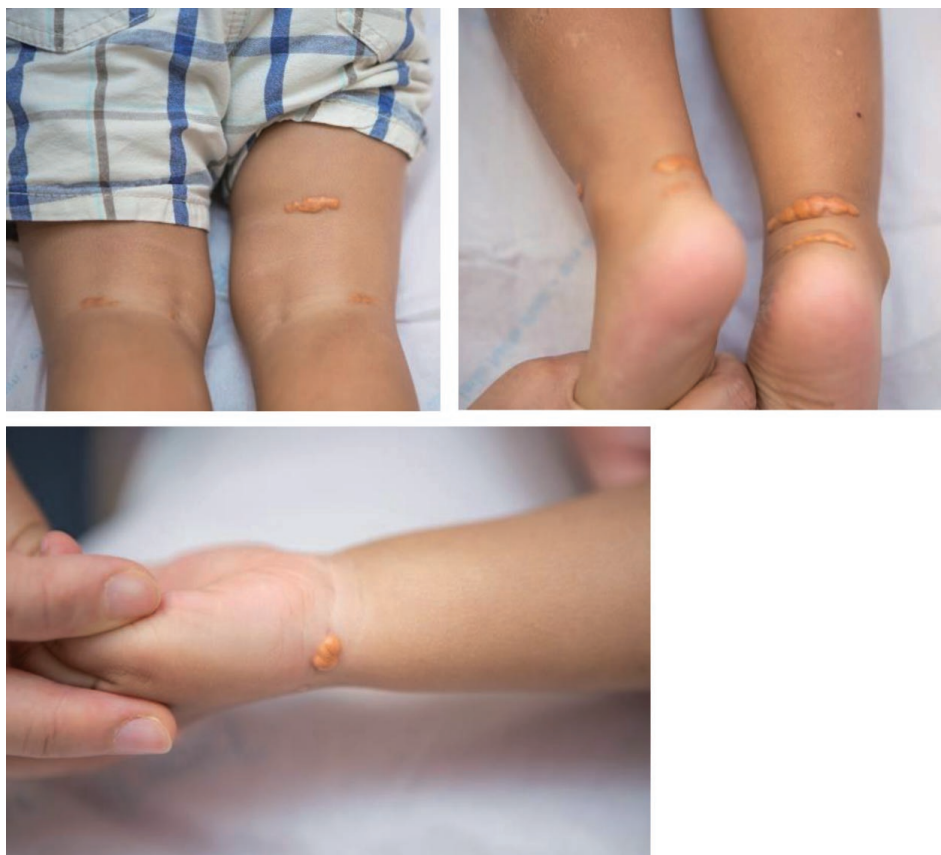

Figure 1

The clinical quiz was prepared by:

SWY To

Department of Paediatrics and Adolescent Medicine, Princess Margaret Hospital, Hong Kong

GWK Poon

Department of Paediatrics and Adolescent Medicine, University of Hong Kong, Queen Mary Hospital, Hong Kong

Answer to "Clinical Quiz" on Pages 119-120

N.B. The Editors invite contributions of illustrative clinical cases or materials to this section of the journal.