

Clinical Quiz

What is the Diagnosis?

CY YEUNG

Case 1 (Figure 1)

A 11-year-old girl's facial appearance and upper body profile.

- List the relevant clinical features in this girl.
- What is the most likely diagnosis?



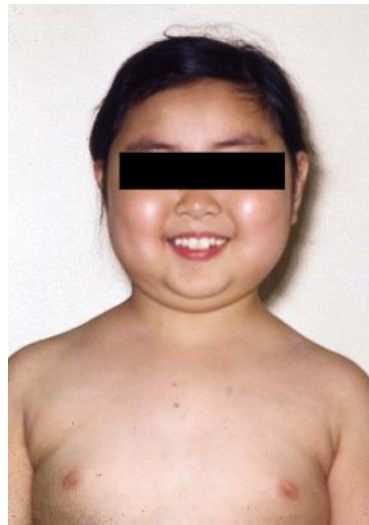

Figure 1a.



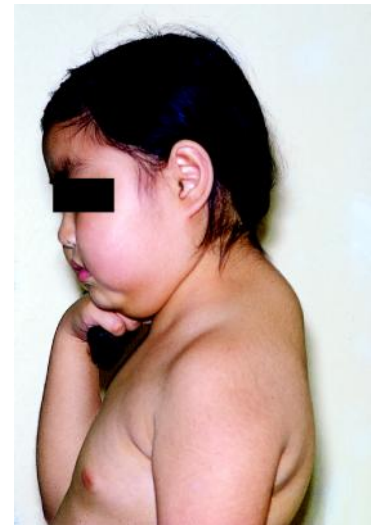

Figure 1b.



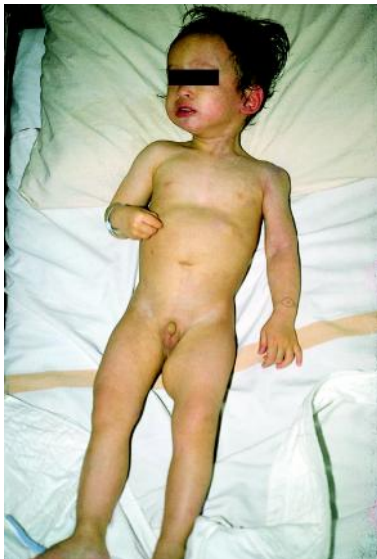

Figure 2a.



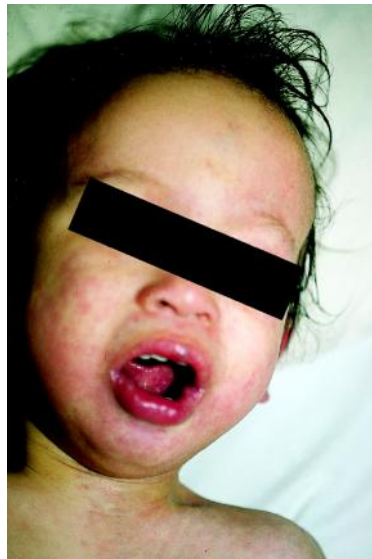

Figure 2b.

Case 2 (Figure 2)

A 4-year-old boy presenting with several soft tissue swellings as shown.

- Describe the relevant clinical features for these pictures.
- What other clinical signs should you be searching for, even if they are not shown here?
- What is the most likely diagnosis?

Answer to "Clinical Quiz" on Page 111

N.B. The Editors invite contributions of illustrative clinical cases or materials to this section of the journal.