

Clinical Quiz

What is the Diagnosis?

CY YEUNG



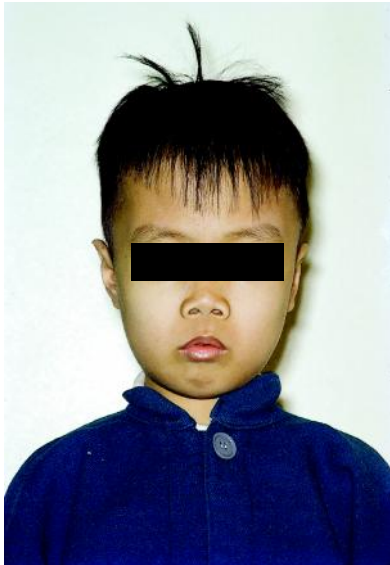

Figure 1a



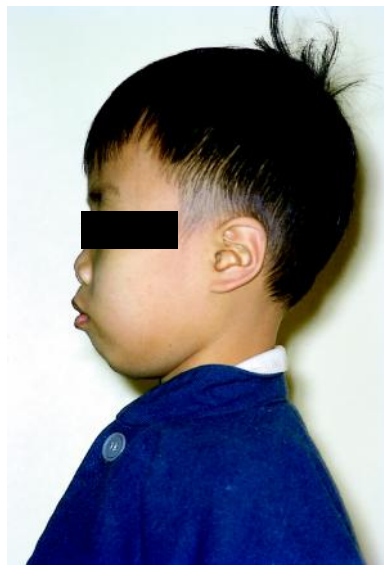

Figure 1b

Case 1 (Figure 1)

A 7-year-old recent immigrant from Quan Sze.

- Describe his facial features.
- What is the most likely diagnosis?
- Why do we not see such features in our patients in Hong Kong?

Case 2 (Figure 2)

A chest radiograph of a 7-year-old boy seen at A & E in the middle of the night.

- What are the important radiographic findings?
- What is the most likely diagnosis?
- Could the child be suffering from this condition for the first time?



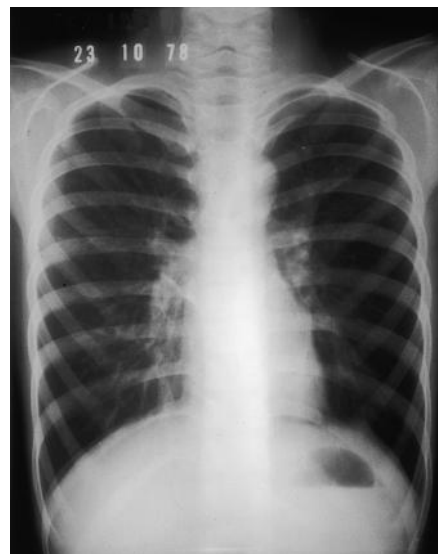

Figure 2