

---

## Clinical Quiz

---

### What is the Diagnosis?

JLF **FUNG**, VCC **HUI**, BHY **CHUNG**

---

#### Case History

This boy was first referred to genetics at 13 months old due to suspected vascular malformation of the left lower limb. He is twin 1 of a twin pregnancy with birth weight 3.23kg. At birth, he was noted to have non-elevated

erythematous lesion over the lateral thigh and knee with no limb asymmetry. Subsequently, there was swelling of the left lower limb since 2-3 months old. Ultrasound finding is compatible with lymphangioma.

He was born from a non-consanguineous Chinese family with negative family history.



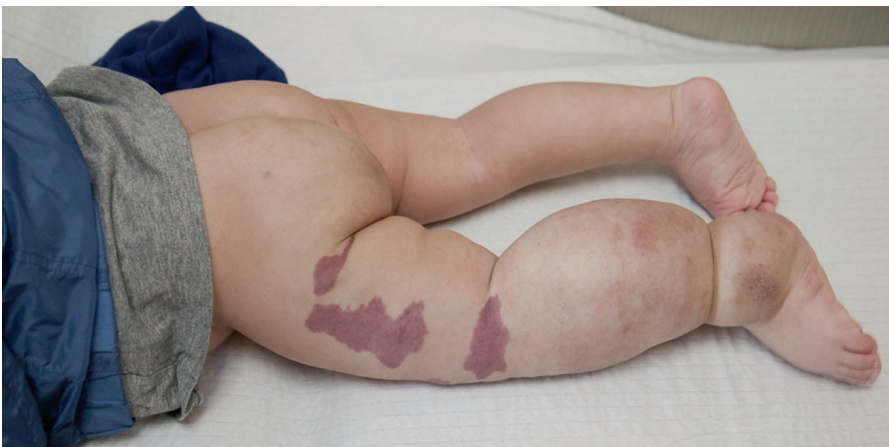

**Figure 1** Clinical photo of patient at 13 months old (with consents for publication by parents).

---

The clinical quiz was prepared by:

JLF **FUNG**

VCC **HUI**

BHY **CHUNG**

Department of Paediatrics & Adolescent Medicine, The University of Hong Kong, Queen Mary Hospital, Pokfulam, Hong Kong

Answer to "Clinical Quiz" on Pages 130-132

N.B. The Editors invite contributions of illustrative clinical cases or materials to this section of the journal.